QVD
BD Cuff+ARI+AR+AXA

Dr Felix Wucherpfennig

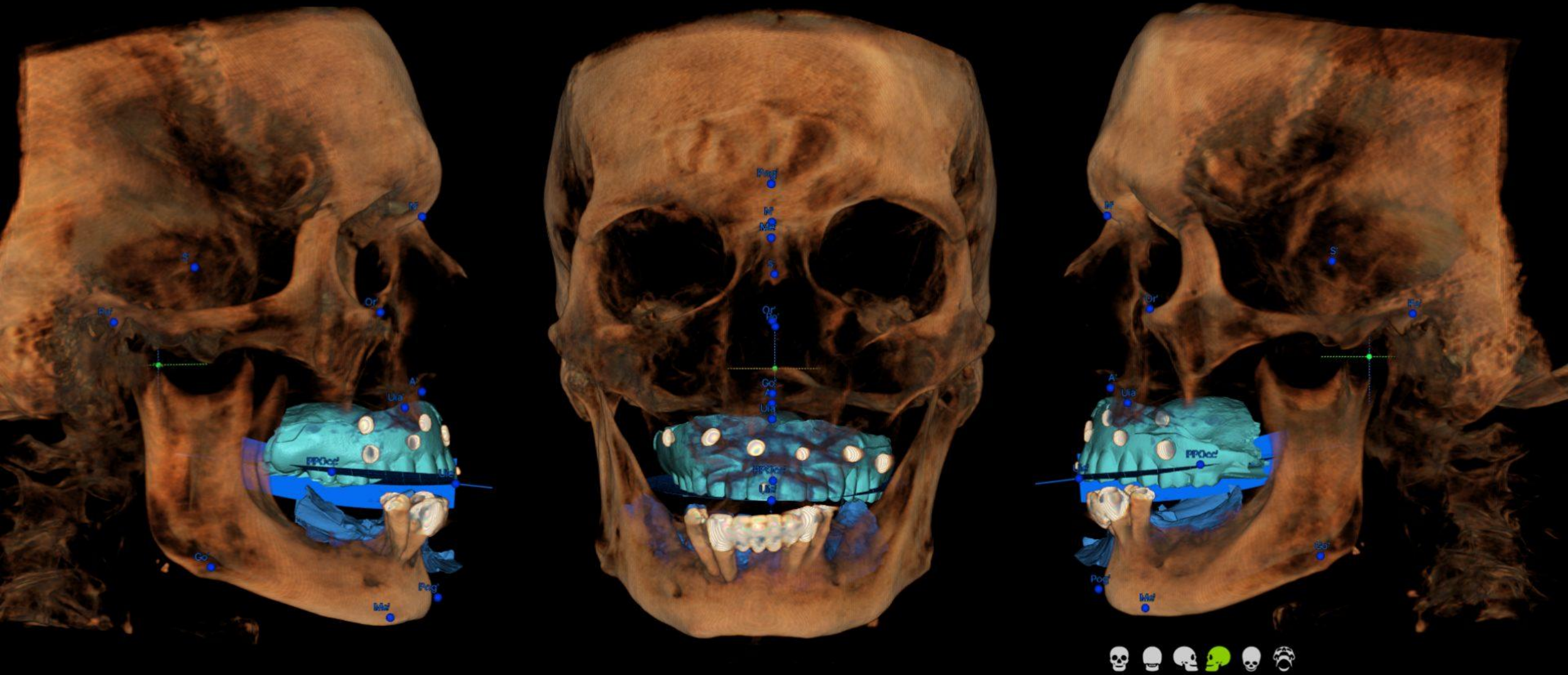


CBCT+Facial Scanner



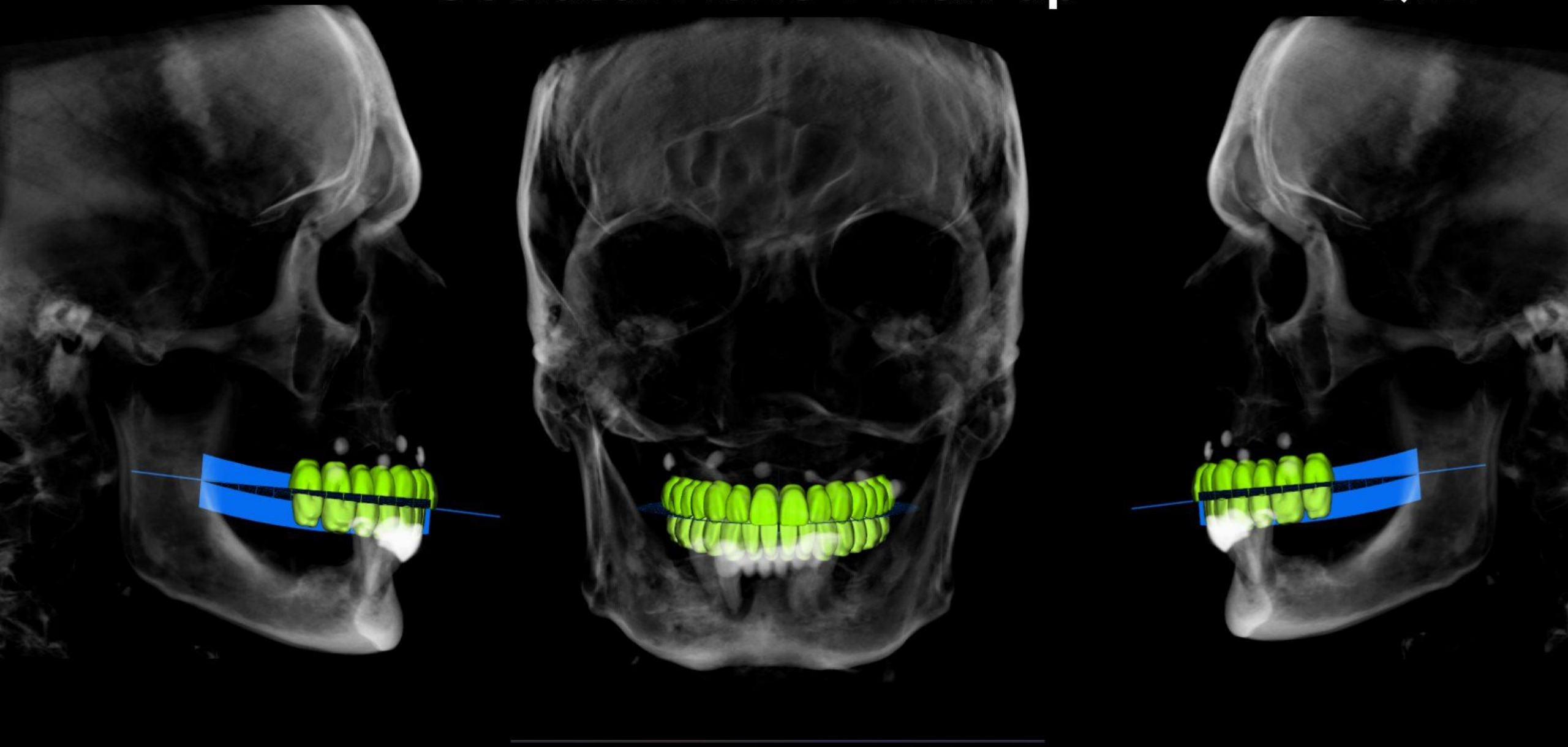
Cephalometric Landamark + Occlusal Plane

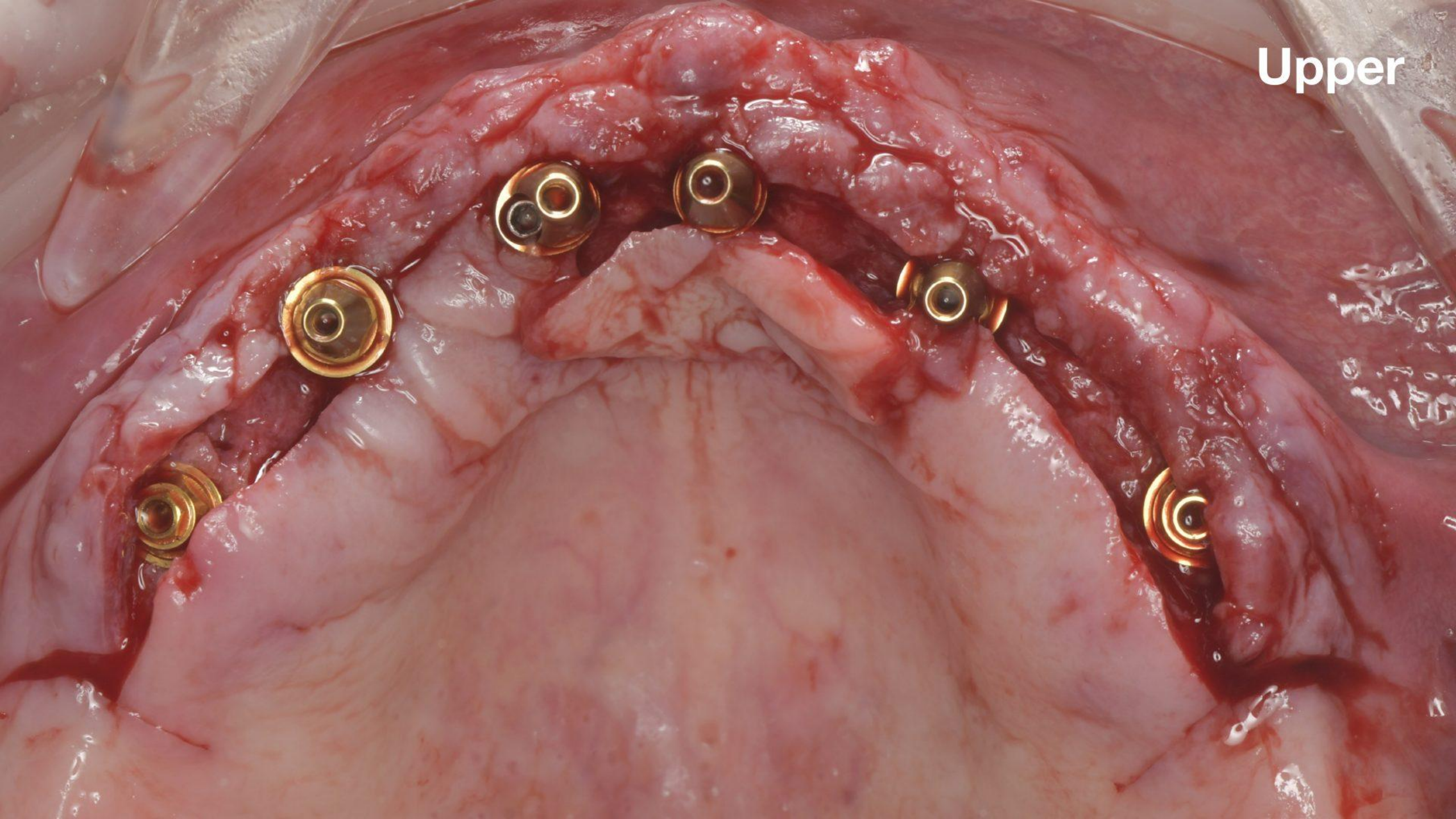
QVD

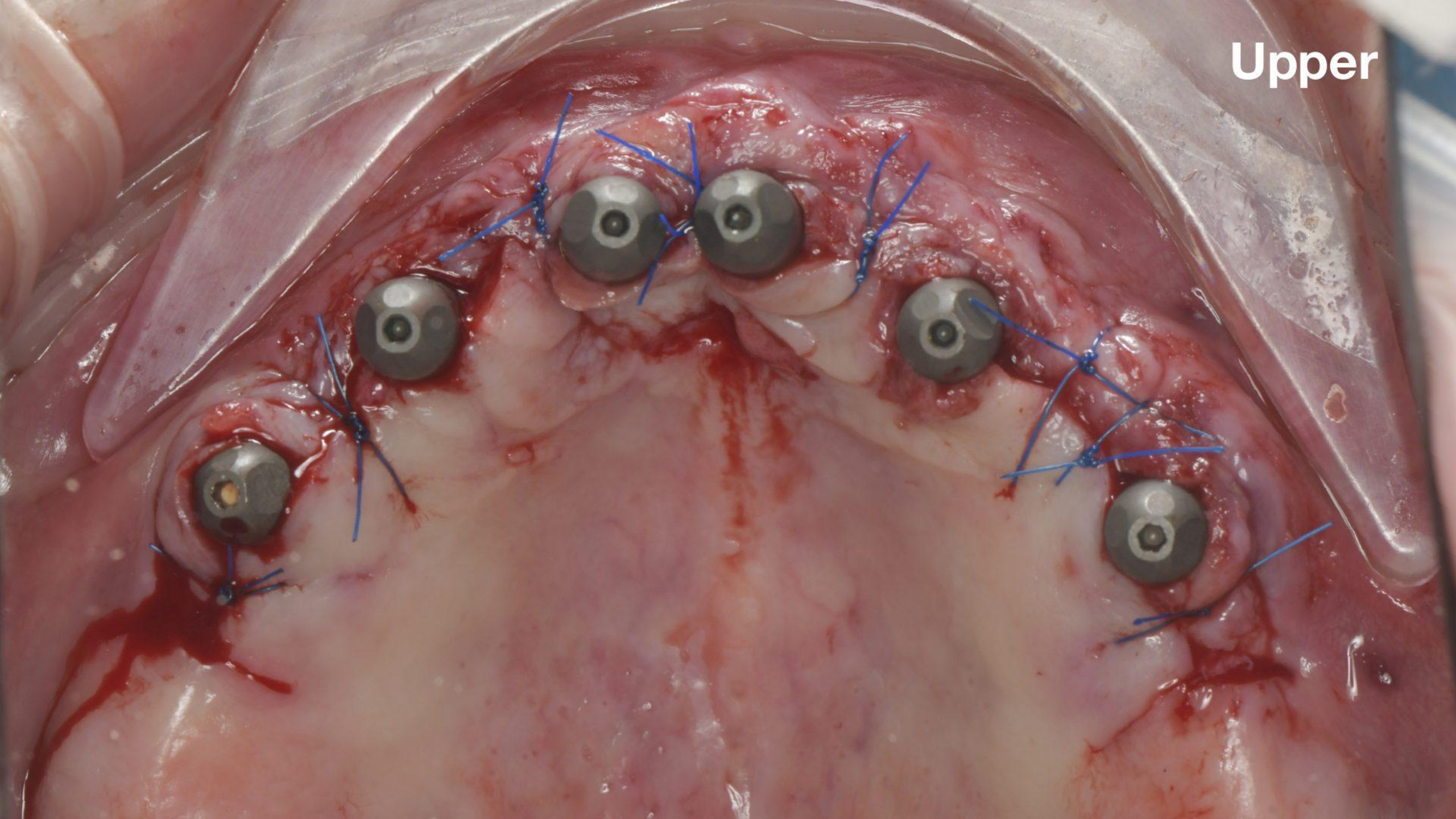


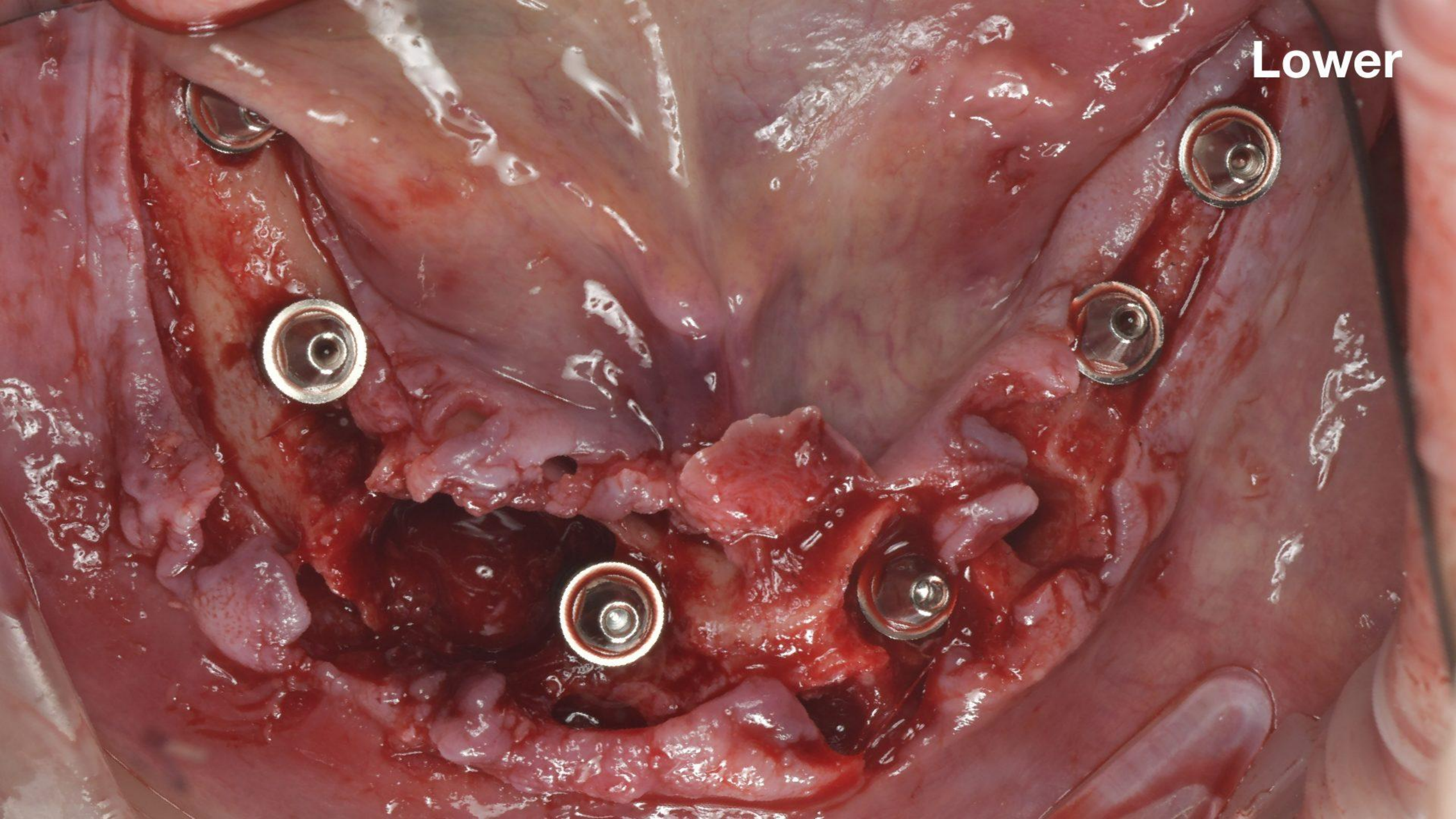
Occlusal Plane + Wax-up

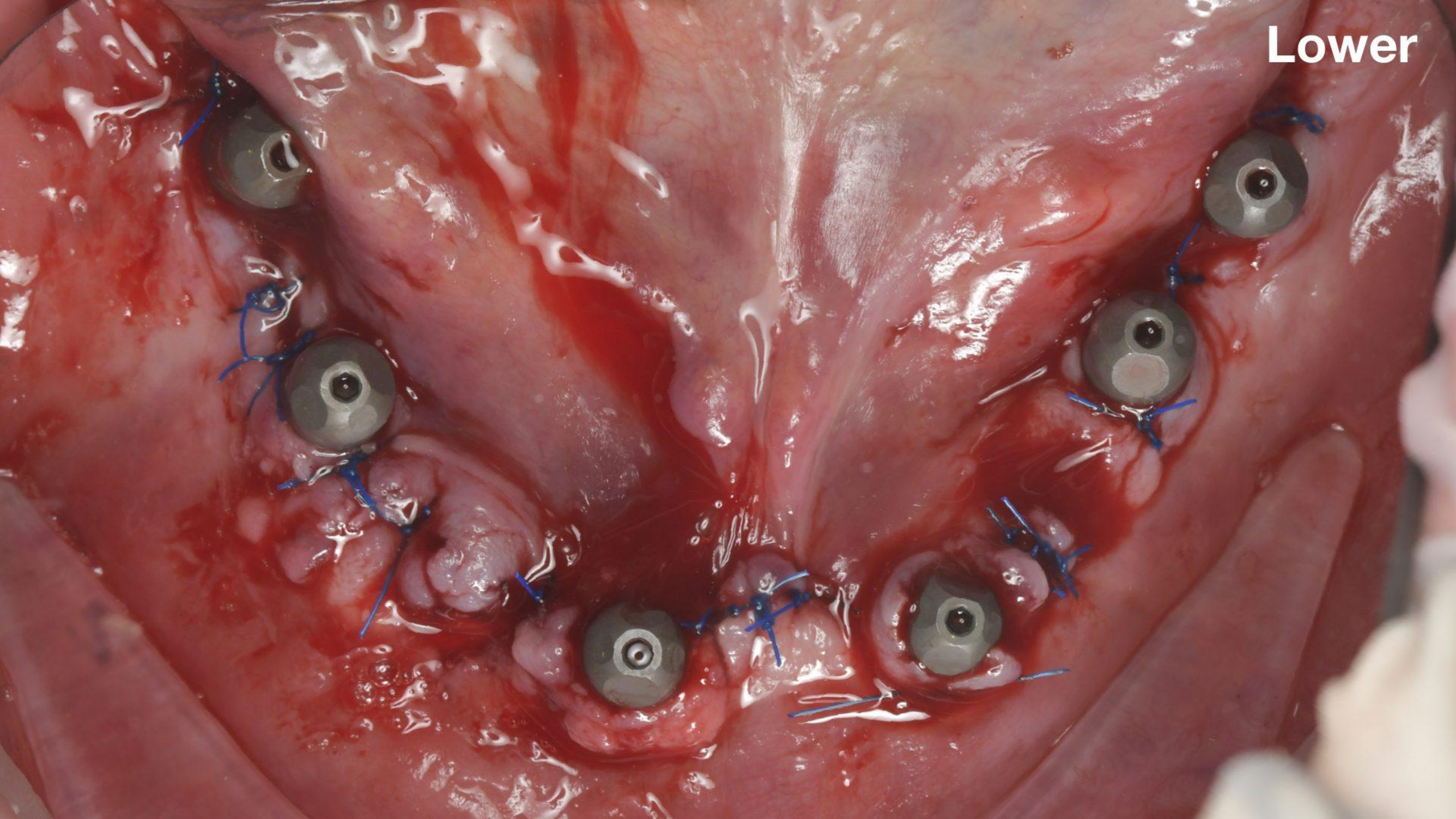
QVD




Upper


Upper


Lower


Lower

Temporaries





Lower





Upper







